ISSN: 2356-7767

Investigation of digenesis in some marine fishes in Red Sea Heba, I. Abdel-Mawla* and Nesreen, S.I. Yousef **

*Fish Diseases Department, Animal Health Research Institute, Ismailia branch, ** Dokki, Giza, Egypt.

Received in 16/1/2019 Accepted in 19/2/2019

Abstract

This study was carried on 140 marine fishes 50 Saurida undosquamis, 40 Scombermorus commerson and 50 Siganus rivulatus which were randomly collected from Al-Adabia, Red Sea and examined for presence of digenea. The infested fishes revealed no external visible abnormal signs except some fishes suffered from slight abdominal distension, somewhat emaciation and anemia. The postmortem findings showed paleness or congestion of the intestine and visceral organs. Enlargement or pale liver and variable degrees of congestion were noticed in some cases. The total prevalence of digenetic trematodes in the examined marine fishes was 32.14%. The highest infestation rate of digenean parasite was recorded in Saurida undosquamis (34%) followed by Siganus rivulatus (32%) and the lowest infestation was in Scombermorus commerson (30%). Five species were isolated and identified as Aponurus laguncula, Lecithocladium angustiovum, Lecithochirium fusiforme, Parantorchis chaetodontis and Gyliauchen papillatus. The morphological description was performed on the structure and the characteristic of each isolate. Infested fishes showed mechanical destruction of the intestinal villi with sloughing of epithelial cells in lumen, necrosis and degeneration of the intestinal villi, some fishes showed hyperplasia of the intestinal villi along with diffuse mucinous degeneration of intestinal epithelium. The liver of some infested fishes showed diffuse vacuolar degeneration of hepatic cells along with congestion of central veins and necrotic changes of some hepatocytes.

Key words: Marine fishes, Red sea, trematodes, digenean, prevalence, histopathological lesions.

Introduction

Parasites are acknowledged among the most detrimental effects on fish stocks all over the world. They cause hindrance in growth, reduce fish production by affecting the normal physiology of fish, lead to diseases and may even cause the deaths of whole school of host fish. Just few parasites don't cause noticeable defects on fish, however, when they increased in numbers an increase in ratio of the harm also occur (Akmirza , 2013). Fish parasitology is one of the more interesting branches for many researchers all over the world especially for the marine fishes for describing the new taxa (Al-Jahdali, 2012 and khasheghbal et

al., **2017**) either for the internal or external parasites. Parasites in wild fish are usually only remarked upon when they are so obvious as to lead to rejection of fish by fishermen or consumers (**Roberts, 2012**)

Marine parasites are of immense ecological and economic importance. Almost groups of marine animals including the various invertebrates, fish, marine birds and reptiles, are hosts to parasites (**Rohde, 2006**). The parasite fauna of marine fishes and invertebrates is extremely rich and diverse and has the largest total biomass. Many parasites are highly pathogenic to their hosts, and may affect their number, reduce the quality of raw fish and fish products, or be harmful to human. Digenean trematodes primarily infect gastro-intestinal tract in marine fish, and their life cycle involves two to four hosts (**Barnes 1980, Al-Zubaidy 2010 and Al-Hasawi (2019)**.

Digenetic trematodes represent the largest group of all internal metazoan parasites as they comprise about 18,000 nominal species. Trematodes have complex life cycles, in which a mollusk serves as the first intermediate host and a vertebrate is usually the definitive host (Al-Zubaidy ,2011). According to Cribb *et al.* (2002), Digenea have over 100 families, well over 1000 genera and many thousands of species, many of them are of great importance to marine ecosystems.

The trematodes are considered as important endoparasites of vertebrates and invertebrates (Díaz-Briz et al., 2012). The digenea are one of the major taxa of parasitic Platyhelminthes and they are invariably endoparasites. Digeneans are heteroxenous and require more than one host to complete their life cycle. The most important limiting factor for digenean dispersal is the intermediate host such as gastropoda and bivalvia (Paperna and Dzikowski, 2006 and Akmirza, 2013). Hemiuridae are a family which comprises the most common parasitic digenean flukes inhabiting the digestive tract of marine fish. Although studies on parasitic worms from Egyptian fish are important in controlling the impact of such parasites on fish health and fish production, relatively little is known on the helminthic fauna of fish in Egypt. (Abdel-Ghaffar et al., 2013)

The aim of the present investigation is to determine the presence of digenetic trematodes that influence some marine fishes from Al-Adabia, Red Sea. Examination of clinical picture with the morphological characters of the detected isolates. The histopathological alterations in tissues of naturally infested fishes induced by isolated digenetic trematodes on different organs were described.

Materials and Methods Fishes:

The present investigation was done using 140 alive marine fishes, 50 *Saurida undosquamis*, 40 *Scombermorus commerson* and 50 *Siganus rivulatus* which were randomly collected from El-Adabia -Red Sea. The collected alive fishes were transported to Ismailia lab in plastic bags partially filled with water according to Langdon and Jones (2002).

Clinical picture:

The fishes were examined carefully, externally and internally for detection of any abnormalities. Musculatures, stomach, intestine and other internal organs were submitted for intensive examination for digenetic trematodes according to **Conroy and Hermann (1981).**

Parasitological examination:

The collected digenetic trematodes were washed in distilled water and fixed by 5% formalin between two slides after relaxation and stained with Semichon's acetocarmine, dehydrated in ascending grades of ethyl alcohol and mounted in Canada balsam according to the methods adapted by **Schmidt (1992)**.

Histopathological examination:

From sacrificed infested fishes, liver, stomach and intestine containing digentic trematodes were fixed in 10% neutral buffered formalin, dehydrated in ascending grades of ethyl alcohol, cleared in xylol and then blocked in paraffin wax. Tissue sections of 5-7 microns thickness were stained with Hematoxylin and Eosin (H&E) according to **Takashima and Hibiya** (1995).

Results and Discussion Clinical picture:

The clinical signs of most examined infested fishes with digeneaiasis revealed no pathognomonic abnormalities except that some fishes suffered from slight abdominal distension, somewhat emaciation and weakness. The postmortem revealed enlargement and pale liver with variable degrees of congestion. Paleness or congestion of the intestine and internal organs in some cases were noticed. Slight bulging of the stomach, and hemorrhage on the mucous membrane with watery food. (Plate 1, 2 and 3). These findings may be due to the effects of the parasites on the gastrointestinal tract resulting in both destruction and alteration of tissue or mechanical blockage of intestinal lumen. The congestion is mainly attributed to the effect of the parasite attachment by its oral and ventral suckers to the intestinal mucosa. These clinical findings are similar to that recorded by El-lamie (2007), El-Ashram and Shager (2008), Abdel-Mawla and Abo-Esa (2011), Abdel-Mawla and El-Ekiaby (2012), Ahmed (2017) and Eissa et al. (2017).

Parasitological findings: Identification of the parasites was carried out according to **Yamaguti (1971)** and their morphometric features in **Order:** Plagiorchiida as follows:

Family: Lecithasteridae Odhner, (1905) Subfamily: Leeithasterinae Genus: Aponurus

Species: Aponurus laguncula Looss, 1907

The adult worm isolated from the intestine of Saurida undosquamis. Small body, narrow, widest near posterior extremity and unarmed Tegument. Pre-oral lobe small or not evident. Oral and ventral sucker subglobular. Pharynx oval. Caeca not easily seen; caecal extremities obscured by eggs; in immature worm and in sections caeca can be seen to reach well into posterior half of post-testicular region. Testes oval; oblique; in anterior hindbody; Seminal vesicle sub-globular, in posterior forebody. Pars prostatica narrow, curved, with relatively few gland-cells. Genital atrium absent. Genital pore median, in anterior forebody. Ovary oval to sub-triangular; posterior to anterior testis and postero-lateral to posterior testis. Seminal receptacle seen only in longitudinal sections. Vitellarium consists of seven irregular follicles immediately posterior to ovary. (Plate 4: A, B & C). This description was similar to that recorded by **Fernandes** *et al.* (2009) from Argentina in *Paralichthys patagonicus*, **Madhavi and Lakshmi (2011)** from Indian mackerel *Rastrelliger kanagurta*, **Al-Zubaidy & Mhaisen (2014)** in Indian mackerel *Rastrelliger kanagurta* from the Red Sea and **Chero** *et al.* (2017) in *Parapsettus panamensis* from the coastal zone of Puerto Pizarro.

Family: Hemiuridae

Genus: Lecithocladium

Species: *Lecithocladium angustiovum* **Yama-guti, (1953).**

Isolated from the stomach and intestine of Saurida undosquamis. Body elongate, Ecsoma tapered posteriorly, usually extended, short and blunt. Cuticular denticulations present on the entire surface of the body proper. The lateral cuticular folds curve backward in a longitudinal direction at the ventral posterior end of the proper body, so that this small midventral area was covered with smooth cuticle, similar to the ecsoma. Oral sucker terminal, cupshaped, with a pair of distinct submedian incisions ventrally. Oral sucker is much larger than the ventral sucker. Oesophagus is very short and frequently turned dorsally. Uterus extends into the ecsoma more than half of its length, coiled between the posterior testis and ovary, running in a dorsal or dextral direction, and occasionally in a sinistral direction. Excretory pore terminal, arms uniting the dorsal and posterior end of the oral sucker. (Plate 4: D). This description was similar to that recorded by Madhavi and Lakshmi (2011)

Family: Hemiuridae

Genus: Lecithochirium

Species: *Lecithochirium fusiforme* **Lühe,** (1901)

Isolated from the intestine of *Saurida undosquamis*. Body elongate, rounded anteriorly but truncate posteriorly. breadth at ovarian level, ecsoma well developed. Oral sucker subterminal. Ventral sucker circular, large. Prepharynx absent. Pharynx large, oesophagus short, ceaca ending at base of ecsoma. Testes two, symmetrical, spherical, postacetabular. Ovary spherical, posttesticular. Uterine coils numerous, fell much of somatic hindbody. Vitellarium equatorial, consist of seven lobes (**Plate 4: E**). This description was similarly to **Akmirza (2013)**.

Family: Faustulidae

Genus: Parantorchis

Species: Parantorchis chaetodontis Yamaguti, 1934

Isolated from the intestine of Scombermorus commerson. Body small, oval to fusiform, spinulate. Oral sucker subterminal, pharynx small, esophagus moderately long, ceca half long. Acetabulum moderately large, situated toward midbody. Testes symmetrical, just medial to ceca in front of acetabulum. Genital pore just behind intestinal bifurcation. Ovary is posterior-dorsal to the ventral sucker and slightly to the right of the median line. The oviduct starts from the posterior-median part of the ovary. The large oblong seminal receptacle is located dorsally with respect to the ovary. The vitelline ducts are guided posteriorly along the ventral wall of the intestinal ceca, then bend towards the midline and, passing along the dorsal side of the testes, form a transversely oblong basin of triangular shape medially located between the testes and dorsally with respect to them. The excretory opening is located at the tip of the dorsoterminal protrusion. A bottle-shaped bubble is located between the testes and dorsally from them to bifurcate to lateral collecting tubes. (Plate 5: A). This description was coincided with that recorded by Cribb et al. (1999).

Super family: Lepocreadioidea

Family: Gyliauchenidae. Ozaki, (1933) Genus: Gyliauchen.

Species: *Gyliauchen papillatus* **Goto and Matsudaira**, (1918)

Isolated from the intestine of *Siganus rivulatus*. Body crescent shaped in life and orange in color, fixed specimens somewhat convex dorsally, tapering gradually anteriorly, with excretory papilla projecting posterodorsally. Cuticle thick and smooth. Oral sucker globular,

slightly subterminal. Ventral sucker globular, near posterior end of body. Prepharynx convoluted, forming 3 or 4 coils, surrounded by glands along entire length. Pharynx oblong to cylindrical, muscular. Esophagus absent. Ceca 2, mostly in midbody third, measuring about one-third to one-fourth of body length. Testes 2, globular, oblique, dorsal to ventral sucker. Seminal vesicle bipartite, parts separated by narrow constriction. Cirrus sac well developed, containing ovoid prostatic vesicle and well-developed, muscular, eversible cirrus. Prostatic cells well developed, surrounding junction of cirrus sac and anterior portion of seminal vesicle. Ovary globular, small compared to testes, dorsal to anterior testis or to junction of 2 testes. Vitellaria follicular, extending from midprepharyngeal region to near anterior level of anterior testis. Uterus preovarian. Genital pore ventral at level of intestinal bifurcation. Excretory bladder with short duct opening at tip of excretory papilla. (Plate 5: B & C). This description was coincided with that recorded by Al-Jahdali and Hassanine (2012), Al-Jahdali (2012, 2013) and Abd El-Latif and Mohammed (2014).

Prevalence of the detected digenetic trematodes:

The total prevalence of digenetic trematodes infested in examined marine fishes was (32.14 %.). Which was nearly similar to the results obtained by **El-Labadi** *et al.* (2006), **El-Ekiaby (2009) and Attia** *et al.* (2018) in which the percentages were 38% from the Gulf of Aqaba, 32.65% in some marine fishes and 33% in sea bass from the Mediterranean Sea, respectively.

Meanwhile, it was higher than that obtained by **Youssef and Derwa** (2005) 6.67% in some fishes from Suez Canal area and Ahmed (2017) 17% in some cultured marine fishes. It was lower than that obtained by **El-Ashram** and Shager (2008) 61.3% in some Red Sea fishes.

This variation in prevalence may not only be

attributed to the change in the climatic conditions, but also to the differences in species of examined fish, size, feeding habits, sampling periods, species of digenetic parasites and the locality from which fish samples collected.

Table (1) showed the prevalence of trematodes in Saurida undosquamis was 34% which was nearly similar to the results obtained by El-Ekiaby (2009) 33.3% in Trachurus mediterraneus, Morsy et al. (2012) 37.8% in Saurida tumbil, Al-Zubaidy and Mhaisen (2014) 32.4% Aponurus laguncula in Indian mackerel Rastrelliger kanagurta from the Red Sea, Yemeni, Abdel-Ghaffar et al. (2015) 33.3% hemiurid digenean parasite Lecithochirium priacanthi from moontail bullseye Priacanthus hamrur and Eissa et al. (2017) 35% in Dicentrarchus labrax. Moreover, it was higher than that obtained by Youssef and Derwa (2005) 28.36% in Sardinella sp., Ekiaby (2009) 26.56% in Pagrus pagrus, Abdel-Mawla & El-Ekiaby (2012) 26% in Seabass fish Morone labrax and Ahmed (2017) 9% in Dicentrarchus labrax & 25% in Dicentrarchus punctatus. Meanwhile, lower than that recorded by Akmirza (2013) Lecithochirium fusiforme 78.6% in Conger conger & 66.7% in Muraena Helena and Chero et al. (2017) 96.49% Aponurus laguncula in Parapsettus panamensis from the coastal zone of Puerto Pizarro.

Moreover, the prevalence of digenetic trematodes in Scombermorus commerson and Siganus rivulatus were 30% and 32% respectively. This result coincided to that obtained by El-Labadi et al. (2006) 30% in Cheilinus abudjubbe, Morsy et al. (2011) 32.8% in Pagrus pagrus fish from red Sea, but higher than that obtained by Youssef and Derwa (2005) 2.25% in Siganus sp., El-Labadi et al. (2006) 18.7% Hexangium sigani in Siganus rivulatus from the Gulf of Aqaba, Hassanine (2007) 20% in Scarus ghobban, El-Ekiaby (2009) 10.34% in Scomberomorus commerson, Al-Zubaidy (2010) 14.3 % in Carangoides bajad from the Red Sea, Madhavi & Lakshmi

(2011) 16.8% from Indian mackerel Rastrelliger kanagurta, Abdel-Mawla & Abo-Esa (2011) 4.6% Neonotoprus trachuri from Siganus rivulatus and Al-Hasawi (2019) 17.19% Gyliauchen volubilis from Siganus rivulatus in the Red Sea. Meanwhile, differs from that recorded by El-Labadi et al. (2006) 50% from Variola louti, Hassanine (2007) 50% from Crenimugil crenilabis, El-Ekiaby (2009) 80% from Atherina sp. and Boussellaa et al. (2016) 42.25% of o Lecithochirium sp. from red-eye round herring Etrumeus golanii.

The variation in prevalence and intensity vary from site to another, depending on fish species, availability of intermediate hosts, difference in physico-chemical properties of environments, season at which samples were collected. Additionally, region of catch and type of food found together with behavior of fish during its life. El-Labadi *et al.* (2006), Al-Zubaidy (2010, 2011), Boussellaa *et al.* (2016), Ahmed (2017) and Eissa *et al.* (2017).

In Saurida undosquamis, and Scombermorus commerson infested with Aponurus laguncula ,Lecithocladium angustiovum ,Lecithochirium fusiforme and Parantorchis chaetodontis there were mechanical destruction of the intestinal villi with sloughing of epithelial cells in lumen, necrosis and degeneration of the intestinal villi. In Siganus rivulatus infested with Gyliauchen papillatus there were hyperplasia of the intestinal villi along with diffuse mucinous degeneration of intestinal epithelium. (Plate 6: A, C and E).

The liver of some infested fishes showed diffuse vacuolar degeneration of hepatic cells along with congestion of central veins and necrotic changes of some hepatocytes. (Plate 6: **B**, **D** & **F**). This result coincided to that obtained by **El-Lamie** (2007), **Ahmed** (2017) **and Eissa** *et al.* (2017) who found that the intestine affected with digenetic trematodes showed severe congestion of the submucosal blood vessels, mucinous degeneration and focal epithelial desquamation in epithelial lining.

Fish species	Common names	N. of exam. fish	N. of inf. Fish	%	Parasitic isolate	Site of infest.
Saurida un- dosquamis (Makarona)	Brushtooth lizardfish	50	17	34	 Aponurus laguncula Lecithocla- dium angus- tiovum Lecitho- chirium fusi- forme 	stomach & intestineintestine
Scomber- morus com- merson (Derak)	narrow-barred spanish mack- erel	40	12	30	- Paran- torchis chae- todontis	- intestine
Siganus rivu- latus (Sigana)	Rabbitfish or Marbled spin- efoot	50	16	32	- Gyliauchen papillatus	- intestine
Total		140	45	96		

 Table (1). The prevalence of digenetic trematodes among some Red Sea fishes

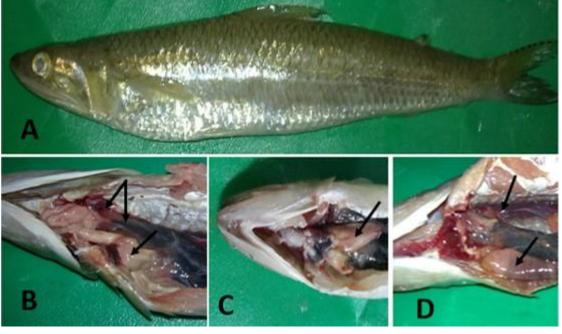

Plate (1): A: *Saurida undosquamis* fish infested with digenea showing slight abdominal distension. **B:** the intestine was empty, paled organs with hemorrhage.

C: paleness in the liver of infested fish.

D: Slight bulging of the stomach, and hemorrhage on the mucous membrane with watery food.

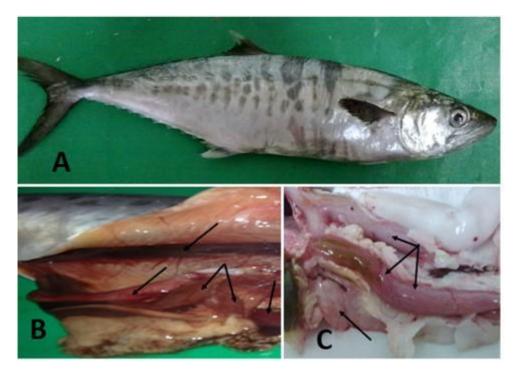

Plate (2). The infested *Scombermorus commerson* showing: A: slight emaciation B: congestion in the internal organs and hemorrhagic liver.

C: the intestine was pale, enlarged with inflammation and the Liver was appeared anemic.



Plate (3). A: The infested *Siganus rivulatus* showing dull appearanceB: Presence of congestion, petechial hemorrhage, darken edges of liver and paleness intestine.

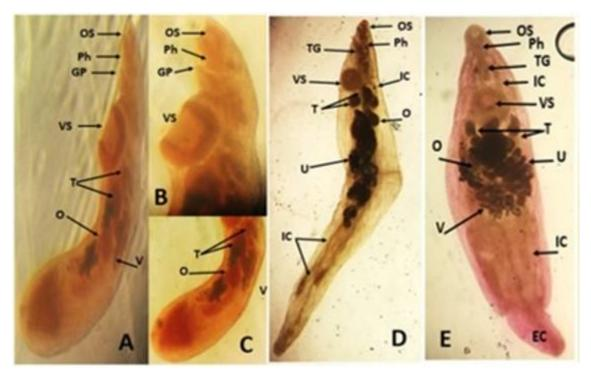

Plate (4). Digenea isolated from Saurida undosquamis A: Aponurus laguncula
B: Anterior part C: Posterior part D: Lecithocladium angustiovum E: Lecithochirium fusiforme. OS: Oral sucker, Ph: Pharynx, Vs: Ventral sucker, U: uterus, V: Vitellaria, O: Ovary, T: testes TG:Terminal genitalia GP: genital pore IC: intestinal caeca, EC: evaginated ecsoma

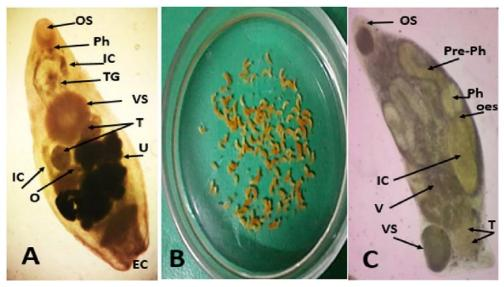

Plate (5). A: *Parantorchis chaetodontis* isolated from *Scombermorus commerson* B: digenetic trematodes isolated from one infested fish of *Siganus rivulatus* C: *Gyliauchen papillatus* isolated from *Siganus rivulatus*.

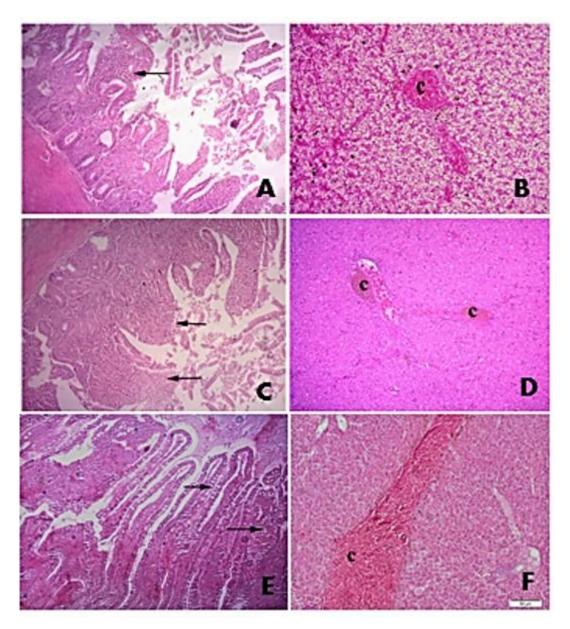

Plate (6). *Saurida undosquamis,* **A:** The intestine showed mechanical destruction of the intestinal villi (arrow) with sloughing of epithelial cells in lumen. H&E. X 200. **B:** liver showed diffuse vacuolar degeneration of hepatic cells along with congestion of central veins (C). H&E. X 200. *Scombermorus commerson,* **C:** necrosis and degeneration of the intestinal villi (arrows) with sloughing of epithelial cells in lumen. H&E. X 200. **D:** multiple congestion of central veins (C) and necrotic changes of some hepatocytes. H&E. X 200. *Siganus rivulatus,* **E:** intestine showing hyperplasia of the intestinal villi along with diffuse mucinous degeneration of intestinal epithelium (arrows). H&E. X 200. **F:** liver showing severe congestion of central veins (C) and degeneration of some hepatocytes. H&E. X 200.

Acknowledgments

We are sincerely thankful to Prof. **Dr. Amina A. Dessouki,** Dept. of Pathology, Fac. of Vet. Med., Suez Canal Univ. for her helpful comments and financial support in histo pathpological examinations during this work.

References

- Ahmed, M.M. Manar (2017). Studies on prevailing parasitic trematodiasis affecting some cultured marine fishes. Master Thesis of aquaculture diseases control. Fish farming and technology institute, Suez Canal University.
- Abdel-Ghaffar, F.; Bashtar, A.R.; Mehlhorn, H.; Abdel-Gaber, R. and Saleh, R. (2013). Morphological and molecular characterization of *Lecithochirium grandiporum* (Digenea: Hemiuridae) infecting the European eel *Anguilla anguilla* as a new host record in Egypt. Parasitol Res 112: 3243– 3250.
- Abdel-Ghaffar, F.; Abdel-Gaber, R.; Bashtar, A.R.; Morsy, K.; Al Quraishy, S.; Saleh, R. and Mehlhorn, H. (2015). Molecular characterization and new geographical record of *Lecithochirium priacanthi* (Digenea: Hemiuridae) infecting the moontail bullseye fish *Priacanthus hamrur* (Perciformes: Priacanthidae) from the Red Sea, Egypt. Parasitol Res. 114: 4471–4477.
- Abd El-Latif, M.E.D.Z. and Mohammed, T.A.A.A (2014). Digenetic trematodes from siganid fish Amphacanthus sigan at Macady Bay, Southern Hurghada, Red Sea, Egypt. Egyptian Journal of Aquatic Research.40, 451–458.
- Abdel-Mawla, I. Heba and Abo-Esa, F.K. Jihan (2011). The most common parasitic diseases in *Siganus revulatus* in Suez Canal area. The Egyption Vet. Med. Assoc., 71(1): 257-270.
- Abdel-Mawla, I. Heba and El-Ekiaby, T. Walaa (2012). Some studies on parasitic infection among Morone labrax (Seabass fish) as bio-indicator of environmental conditions. Egyptian Journal for Aquaculture, Vol. 2 No. 3
- Akmirza, A (2013). Digenean trematodes of fish in the waters off Gökçeada, the Aegean

Sea, Turkey. J. Black Sea/Mediterranean Environment. Vol. 19, No. 3: 283 298.

- **Al-Hasawi, M.Z. (2019).** Environmental Parasitology: intestinal helminth parasites of the siganid fish Siganus rivulatus as bioindicators for trace metal pollution in the Red Sea. Parasite 26 (12), 1 -11.
- Al-Jahdali, M.O. (2012). Infrapopulations of Gyliauchen volubilis Nagaty, 1956 (Trematoda: Gyliauchenidae) in the rabbitfish Siganus rivulatus (Teleostei: Siganidae) from the Saudi coast of the Red Sea. Parasite 19 (3), 227–238.
- Al-Jahdali, M.O. (2013). New intestinal trematodes from siganid fishes off the Saudi coast of the red sea. Acta Zool. Acad. Sci. Hung. 59 (1), 3–12.
- Al-Jahdali, M.O. and Hassanine, R.M.E. (2012). The life cycle of *Gyliauchen volubilis* Nagaty, 1956 (Digenea: Gyliauchenidae) from the Red Sea. J. Helminthol. 86 (2), 165 –172.
- Al-Zubaidy, A.B. (2010). First Record of Lecithochirium sp. (Digenea : Hemiuridae) in the Marine Fish Carangoides bajad from the Red Sea,Coast of Yemen. JKAU: Mar. Sci., Vol. 21, No. 1, pp: 85-94.
- Al-Zubaidy, A.B. (2011). Digenetic Trematodes (Bucephalidae: Bucephalus Baer, 1827 and Rhipidocotyle Diesing, 1858)
 From Red Sea Fishes, Yemen Coast. JKAU: Mar. Sci., Vol. 22, No. 1, pp: 45-64.
- Al-Zubaidy, A.B. and Mhaisen, F.T. (2014). Four new records of trematodes from the Indian Mackerel *Rastrelliger kanagurta* (Cuvier, 1816) from the Yemeni coastal waters of the Red Sea. American Journal of Biology and Life Sciences 2014; 2(6): 141-145.

Arya, L.K.; Rathinam, S.R.; Lalitha, P.; Kim, U.R.; Ghatani, S. and Tandon, V. (2016). Trematode Fluke Procerovum varium as Cause of Ocular Inflammation in Children, South India. Emerging infectious diseases, Volume 22, Number 2, 192: 200.

- Attia, A. Abou Zaid; Eman, K. Bazh; Abdelrazek, Y. Desouky and Abdelrahman, A. Abo-Rawash (2018). Metazoan parasite fauna of wild sea bass; *Dicentrarchus labrax* (Linnaeus, 1758) in Egypt. Life Sci. J.;15(6): 48-60.
- Barnes, R.D. (1980). Invertebrate Zoology. Philadelphia, PA: Saunders College. 1089 p.
- Boussellaa, W.; Boudaya, L.; Derbel, H. and Neifar, L. (2016). A new record of the Lessepsian fish *Etrumeus golanii* (Teleostei: Clupeidae) in the Gulf of Gabes, Tunisia, with notes on its parasites. Cah. Biol. Mar. 57: 389-395.
- Chero, J.D.; Cruces, C.L.; Minaya, D.; Iannacone, J. and Sáez, G. (2017). Community structure of metazoan parasites of the Panama spadefish *Parapsettus panamensis* (Perciformes: Ephippidae) from the coastal zone of Tumbes, Peru. Pan-American Journal of Aquatic Sciences, 12(2): 155-165.
- Conroy, D.A. and Hermann, L.R. (1981). Textbook of fish diseases. T.F.H. Publ., West Sylvania.
- Cribb, T.H.; Anderson, G.R. and Bray, R.A. (1999). Faustulid trematodes (Digenea) from marine fishes of Australia. Syst Parasitol. Oct; 44(2): 119-38.
- Cribb, T.H.; Chisholm, L.A. and Bray, R.A. (2002). Diversity in the monogenea and digenea: does lifestyle matter? International Journal for Parasitology. 32: 321-328.
- Díaz-Briz, L.; Martorelli, S.R.; Genzano, G. and Mianzan, H.W. (2012). Parasitism (Trematoda, Digenea) in medusae from the southwestern Atlantic Ocean: Medusa hosts, parasite prevalences, and ecological impli-

cations. Hydrobiologia, 690: 215-226.

- Eissa, I.A.M.; Mona, M. Ismail; Aly, S.M. and Manar, M.M. Ahmed (2017). Studies on Prevailing Parasitic Trematodiasis Affecting Some Cultured Marine Fishes in Ismailia Governorate. SCVMJ, XXII (2): 165 -183.
- **El-Ashram, A.M. and Shager, G.E. (2008).** Studies on enteric parasitic diseases caused by prevailing helminthes among some marine fishes from the red sea. Abbassa Int. J. Aqua., 16, 415 - 444.
- El-Ekiaby, T. Walaa (2009). Light and Electron microscopic studies on certain parasites of some marine fishes. Ph.D. Thesis, Zoology Dept., Fac. of Sci., Zagazig. Univ.
- EL-labadi, S.N.; Ismailn, S. and Khalaf, M. (2006). Intestinal Digenetic Trematodes of Some Fishes from the Gulf of Aqaba, Red Sea. Pakistan J. Zool., vol. 38(1), pp. 43-48.
- El-Lamie, M. Maather (2007). Studies on the parasitic diseases in some marine fish. Ph. D. Thesis, Fac. of Vet. Med., Dept. of Fish Diseases and Management, Suez Canal University.
- Fernandes, B.M.M.; Arci, A.D.N. and Cohen, S.C. (2009). New data on some species of Monogenea and Digenea parasites of marine fish from the coast of the State of Rio de Janeiro, Brazil. Rev. Bras. Parasitol. Vet., Jaboticabal, v. 18, n. 2, p. 13-18.
- Goto, S. and Matsudaira, Y., (1918). On Dissotrema papillatum n,g., n. sp. an Amphistomoid Parasite from a Marine Fish. Journ. Coll. Sc. Imp. Univ. Tokyo, Vol. XXIX, art. 8.
- Hassanine R.M. EL-S. (2007). Trematodes from Red Sea fishes: Prosteganoderma brayi gen. nov., sp. nov. (Zoogonidae Odhner, 1902) and Forticulcita mugilis sp.

nov. (Haploporidae Nicoll, 1914). Helminthologia, 44, 4: 183 – 187.

- Khasheghbal, M.; Pazooki, J. and Shokri, M.R. (2017). Metazoan parasites of Otolithes ruber (Perciforme: Sciaenidae) of the Persian Gulf off Hendijan Region, Iran. Indian J. of Geo Marine Sciences. Vol. 46 (06): 1175-1182.
- Langdon, J. and Jones, B. (2002). Design and implementation of health testing protocols for fish with special reference to sample size, test sensitivity and specificity, predictive value and risk, Australian Standard diagnostic techniques for fish diseases.
- **Looss, A. (1907).** Zur Kenntnis der Distomenfamitie Hemiuridae. Zoologischer Anzeiger, 31,585-620.
- Lühe M.V. (1901). Zool. Anz. Lpz. 24, 394–403, 473–8.
- Madhavi, R. and Lakshmi, T.T. (2011). Metazoan parasites of the Indian mackerel, *Rastrelliger kanagurta* (Scombridae) of Visakhapatnam coast, Bay of Bengal. J Parasit Dis. 35(1): 66–74.
- Morsy, K.; Abd El-Monem, S. and Bashtar, A.R. (2011). Morphological and morphometric characterization of a new digenetic trematode, Proenenterum sp.n., infecting the common sea bream Pagrus pagrus from the Red Sea in Egypt. J. of American Science; 7(12): 262-267.
- Morsy, K.; Bashtar, A.R.; Abdel-Ghaffar, F. and Baksh, W. (2012). First record of *Lecithochirium grandiporum* (Digenea: Hemiuridae) infecting the lizard fish *Saurida tumbil* from the Red Sea. Parasitol Res 111(6): 2339–2344.
- Paperna, I. and Dzikowski, R. (2006). Digenea (Phylum Platyhelminthes). In: Fish Diseases and Disorders. Volume 1: Protozoan

and Metazoan Infections, (ed., T.K.Woo), CAB International, pp. 345-390.

- **Roberts, R.J. (2012).** Fish pathology, 4th Edition, Wiley-Blackwell.
- Rohde, K. (2006). Preface. In: Afonso-Dias, G. Menezes, K. MacKenzie and J.C. Eiras (Eds) 2008. Proceedings of the international workshop on marine Parasitology. Applied aspects of marine Parasitology. Arquipelaga. Life and Marine Sci. supplement: 6: xiv-49p.
- Schmidt, G.D. (1992). Essentials of Parasitology. Fifth ed, Brown, C. Publishers, USA.
- Takashima, F. and Hibiya, T. (1995). An atlas of fish histology: normal and pathological features, 2nd edn. Gustav Fischer Verlag, Stuttgart, New York: 213.
- Yamaguti, S. (1934). Studies on the helminth fauna of Japan. Part 2. Trematodes of fishes, I. Japanese Journal of Zoology, 5, 249–541.
- Yamaguti, S. (1953). Parasitic worms mainly from Celebes. Part 3. Digenetic trematodes of fishes. ActaMedica Okayama 8(3): 281– 283.
- Yamaguti, S. (1971). Synopsis of the digenetic trematodes of vertebrates. Keigak Publishing Company, Tokyo, Japan; 1074 p.
- Youssef, M. Eman and Derwa, H.I. (2005). Digenetic trematodes from some marine fishes in Suez Canal area. EVMSPJ. Vol. II (2): 246-352.
- Zakia, A.M.; Faten, F. Mohammed and Abdel-Rahman, A. (2012). Eco-monitoring of climate impact on *Tilapia niloticus* performance and development of different histopathological changes. Global Veterinaria 8 (3): 209 – 221.