



Animal Health Research Journal

P-ISSN : 2356-7767 On Line-ISSN : 2535-1524

Journal Homepage: <https://animalhealth.ahri.gov.eg/>

Research Paper

Risk assessment of *Fasciola hepatica* antibodies in milk and their impact on milk production

Eman, Shukry*; Eman, Elkhawaga*; Kheder, Z.A.**; Elsaïd, Mohamed Saafan*; Noha, B. Elbarbary*** and Hend, M. Fikry****

*Food hygiene, Mansoura Branch; **Biochemistry, Nutritional Deficiency and Toxicology; ***Parasitology Department and ****Department of Biochemistry, Pharmacology. Animal Health Research Institute (AHRI), Mansoura Branch, Agriculture Research Center (ARC), Dokki, Giza, Egypt

Received in 17/4/2025
Received in revised from
13/5/2025
Accepted in 18/6/2025

Keywords:

Fascioliasis,
Serum biochemical profiles,
Oxidative stress profiles,
milk composition.

Abstract

Fascioliasis is an endemic parasitic disease affecting both humans and animals, causing significant health issues and substantial economic losses. This study aimed to evaluate the risk associated with the presence of antibodies against *Fasciola hepatica* in milk and to assess its impact on milk production and composition. Samples of feces, milk, and serum were collected from 100 cattle across various farms in Dakahlia Governorate, Egypt, and analyzed for *Fasciola* infection. The results revealed a 27% infection rate. Infected cattle exhibited significantly elevated hepatic enzyme levels, including aspartate aminotransferase, alanine aminotransferase, γ -glutamyl transferase, and glutamate dehydrogenase, as well as increased serum urea and creatinine levels. Immunological profiling indicated a significant increase in serum interleukin (IL)-4, IL-10, and transforming growth factor-beta levels, alongside a marked decrease in interferon- γ . Oxidative stress markers showed significantly reduced glutathione levels, with elevated serum nitric oxide and malondialdehyde concentrations. Milk analysis demonstrated a significant reduction in fat, solids-not-fat (SNF), protein, and lactose content, coupled with an increase in salt concentration and pH. Additionally, total mesophilic bacterial counts and somatic cell counts in milk were significantly elevated. These findings suggest that *Fasciola hepatica* infection induces oxidative stress, adversely affecting milk composition and quality, thereby leading to considerable economic losses and posing health risks to both animals and humans.

Introduction

Fascioliasis is a globally distributed disease affecting at least 50 countries and imposing

substantial economic burdens on production systems (Fanke *et al.*, 2017). It affects a wide range of animal species, including horses, cat-

Corresponding author: Hend Mohamed Fikry Ahmed Salah, Food Hygiene, Mansoura Branch, Animal Health Research Institute (AHRI), Nadi El-Seid Street, Dokki P.O., Giza 12618, Agriculture Research Center (ARC), Giza, Egypt.
Email address: dr_hend_fikry@yahoo.com

tle, sheep, camels, and others, with reported prevalence rates reaching up to 59% (**Charlier et al., 2016**). In Egypt, fascioliasis is an enzootic disease among farm animals, constituting a significant public health concern (**Boray, 1969**). The disease results in approximately 30% losses in milk and meat production, leading to considerable financial detriment, as noted by the Egyptian General Organization of Veterinary Services (**GOVS, 1998**). Fascioliasis is caused by the digenean trematodes *Fasciola hepatica* and *Fasciola gigantica* (**Arjona et al., 1995**). Freshwater snails of the genus *Lymnaea truncatula* serve as intermediate hosts where asexual reproduction occurs, producing numerous metacercariae (**Vignoles et al., 2015**). These metacercariae contaminate water sources and, upon ingestion by definitive hosts, penetrate the intestinal wall and migrate to the liver within approximately six weeks. The flukes invade the bile ducts, where they mature and begin egg production (**Andrews, 1999**). This migration through liver parenchyma causes cellular membrane damage and necrosis to hepatocytes and biliary epithelium, leading to elevated serum hepatic enzymes due to leakage (**Behm and Sangster, 2008**). Fascioliasis may also suppress immune responses, increasing susceptibility to various pathogens, particularly bacterial infections.

The impact of fascioliasis and its treatment on milk yield and composition in dairy cows has been previously evaluated (**Novobilský and Höglund, 2009**). For instance, **Vercruyse and Claerebout (2001)** reported reductions in annual herd milk fat and protein content correlated with increased *F. hepatica* antibody levels by 0.06% to 0.09% and 0.05%, respectively. Given these effects, the present study was designed to investigate the impact of *Fasciola* infection on animal health and its consequent effects on milk constituents.

Materials and Methods

Collection of Samples

A total of 100 dairy cows, aged between 1 and 1.5 years, were selected from farms in Dakahlia Governorate. All animals underwent a thorough clinical examination for fascioliasis. The cows were monitored on the farms for one month while being fed dry chow to observe the presence of *Fasciola* eggs in their feces.

Rectal fecal samples were collected directly using disposable plastic gloves and labeled accordingly. Individual milk and blood samples were obtained from each cow. Before milk sampling, the udder was thoroughly cleaned, and the teats were disinfected by dipping. Approximately 250 ml of milk was collected per cow, discarding the initial streams to avoid contamination. Milk samples were collected in sterile containers and immediately transported to the laboratory in insulated iceboxes. They were analyzed for compositional parameters and subjected to total mesophilic bacterial count and somatic cell count.

Blood samples (5 ml) were drawn from the jugular vein into sterile tubes. Serum was separated by centrifugation and transferred into labeled sterile Eppendorf tubes for further analysis. Both milk and serum samples were stored at -20°C until further examination. Prior to analysis, frozen milk samples were thawed at room temperature and centrifuged at 3000 rpm for 10 minutes to separate components, as described by **Attia et al. (2017)**.

The study protocol was approved by the Animal Health Research Institute (AHRI), Agriculture Research Centre (ARC), Giza, Egypt (Approval code:ARC/AHRI/53/25).

Fecal examination

Fecal samples were examined for the presence of *Fasciola* eggs using the sedimentation technique, considered the gold standard diagnostic method (**Soulsby, 1968**). Briefly, 10 g of feces was thoroughly mixed with 200 ml of water and passed through a sieve to remove large debris. The suspension was then allowed to stand undisturbed for approximately 30 minutes to permit sedimentation of eggs. After decanting the supernatant carefully, the sediment was collected and examined microscopically under a dissecting microscope for the presence of *Fasciola* eggs.

Enzyme-linked Immunosorbent Assay (ELISA)

Serodiagnosis of fascioliasis in serum and milk samples was performed using the Monoscreen Ab *F. hepatica* ELISA kit (Bio-X Diagnostics). Milk samples were diluted 1:50, and serum samples were diluted 1:100 in accordance with the kit instructions and the procedure described

by **Harlow and Lane (1988)**. The diluted samples were incubated with horseradish peroxidase-conjugated antibodies specific for *Fasciola hepatica* antigens. After incubation, the reaction was developed, and optical density was measured to determine antibody presence and levels.

This indirect ELISA protocol enables sensitive and specific detection of antibodies against *Fasciola hepatica* in both serum and milk, facilitating diagnosis and monitoring of infection status.

Analyses of Milk Samples

Total Mesophilic Count

Serial decimal dilutions were prepared following the ISO International Organization standards (2017). Initially, 9 ml of sterile 0.1% peptone water was mixed with 1 ml of milk to achieve a 1:10 dilution, which was homogenized by shaking for 5–10 seconds. Subsequently, 1 ml of this initial dilution was transferred into 9 ml of sterile 0.1% peptone water to obtain further dilutions. Aliquots (1 ml) of the original samples and serial tenfold dilutions were plated onto standard plate count agar (Oxoid, CM0463) as per ISO (2013). Plates were incubated aerobically at 30°C for 72 hours before colony enumeration. This procedure follows the widely accepted pour plate method used for aerobic mesophilic bacterial counts in milk and dairy products, providing an estimate of the viable bacterial population.

b. Somatic Cell Count (SCC)

Somatic cell counts in milk samples were determined using cell-specific fluorescent dyes analyzed by flow cytometry and microscopy, representing current state-of-the-art methodology for SCC detection in dairy quality assessment (**Ferronato *et al.*, 2018**). This approach allows for rapid, accurate quantification of somatic cells, which are indicators of udder health and milk quality.

c. Compositional Parameters Measurement of Milk

Milk compositional analysis, including protein, fat, lactose, and solids-not-fat (SNF) percentages, was performed using a milk scanning apparatus (**Franke Gerber-type, Gerber, 1998**).

This standardized method provides reliable and precise quantification of key milk constituents critical for assessing quality and nutritional value.

Analyses of Serum Samples

Serum Biochemical Analysis:

Serum levels of alanine transaminase (ALT), aspartate aminotransferase (AST), urea, and creatinine were measured using commercial kits supplied by Human Co., Germany, to evaluate liver function and renal status. Oxidative stress markers, including glutathione (GSH), malondialdehyde (MDA), nitric oxide (NO), and total antioxidant capacity (TAC), were quantified using commercial kits from Biodiagnostic, Egypt. All biochemical and oxidative stress parameters were determined spectrophotometrically using a 5010 V5+ photometer (RIELE Co., Germany), following the manufacturer's protocols (**Nasreldin and Zaki, 2020**).

Serum levels of glutamate dehydrogenase (GDH) and gamma-glutamyl transferase (GGT) were quantified using enzyme-linked immunosorbent assay (ELISA) kits specific for bovine species (Cloud-Clone Corp., USA). Additionally, serum GGT concentration was determined quantitatively by an enzymatic kinetic assay using a 5010 V5+ photometer (RIELE Co., Germany) and commercial reagents from Pointe Scientific, USA, according to the manufacturers' instructions.

Immunological Studies:

Immunological parameters including interferon-gamma (IFN- γ) and interleukin-4 (IL-4) were measured using bovine-specific ELISA kits (RayBiotech, USA). Levels of interleukin-10 (IL-10) and transforming growth factor-beta 1 (TGF- β 1) were determined using corresponding bovine ELISA kits obtained from Cusabio, USA, following established protocols (**Nasreldin and Zaki, 2020**).

Statistical Analysis

Data were analyzed using Student's *t*-test to compare serum biochemical parameters, cytokine profiles, oxidative stress markers, and milk composition between control and infected groups. Differences were considered statisti-

cally significant at $P \leq 0.05$ (Field, 2013).

Results

Fecal Examination findings

Characteristic large yellowish oval eggs of *Fasciola hepatica* were identified in the feces of 17 cattle. Repeated fecal examinations conducted over the course of a month detected eggs in an additional 10 samples, bringing the

total number of positive samples to 27.

ELISA Test findings

The ELISA test performed on milk and serum samples yielded positive results in the same 27 cattle that tested positive by fecal examination (Fig. 1).

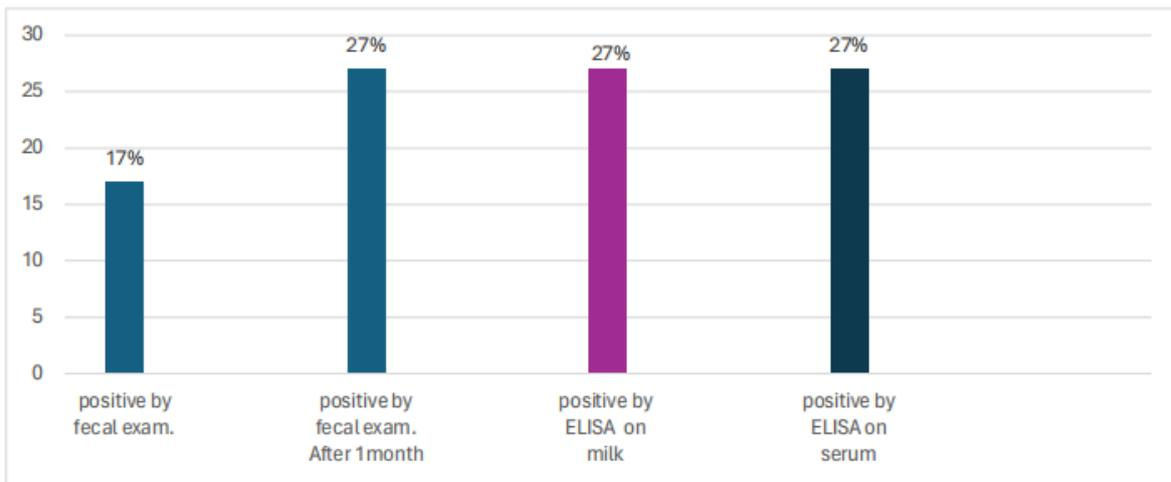

Figure (1). The Positive cases by fecal examination and ELISA test on milk and serum samples.

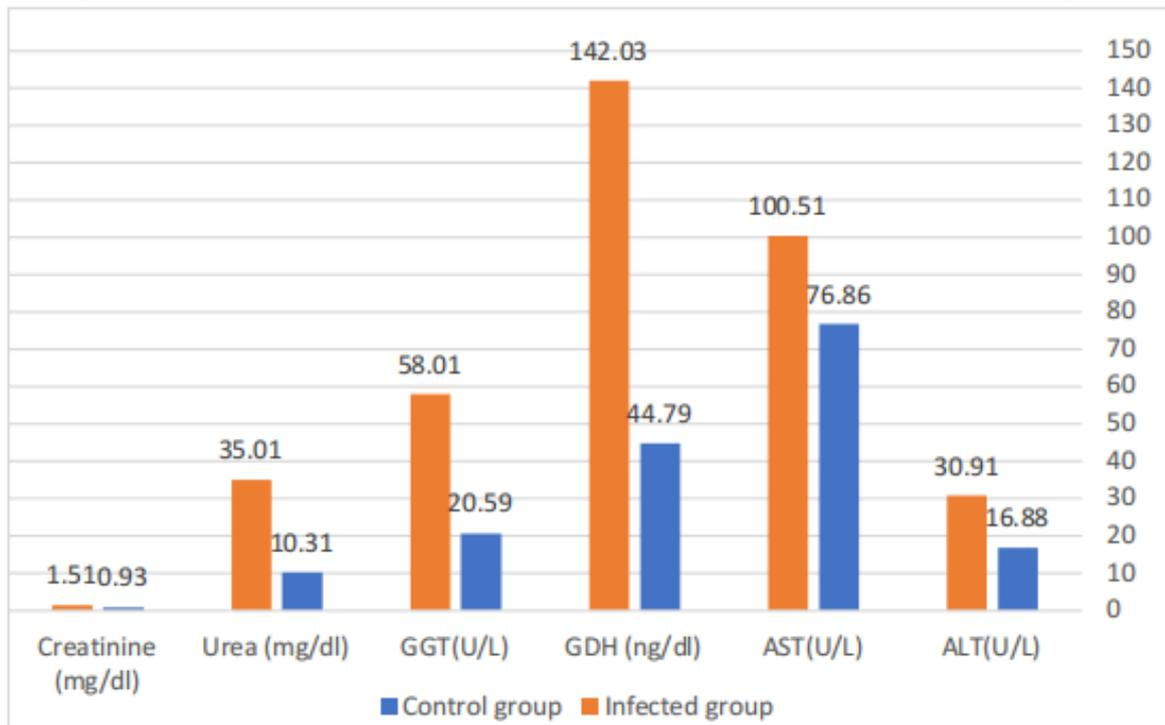

Figure (2). Serum biochemical profiles (Mean± S.E) (control group and infected cattle)

Table (1). Cytokine profiles (Mean± S.E) for control group and infected cattle

Cytokine profiles	Control group	Infected group
IL-4	45.01± 1.02 ^b	326.01 ±10.66 ^a
IL-10	7.79± 0.09 ^b	28.02 ±0.06 ^a
TGF β1	11.39 ±0.51 ^b	42.12± 0.61 ^a
IFN-γ	0.83 ± 0.01 ^a	0.56 ±0.01 ^b

*a, b in the same rae indicate significant differences, p<0.05

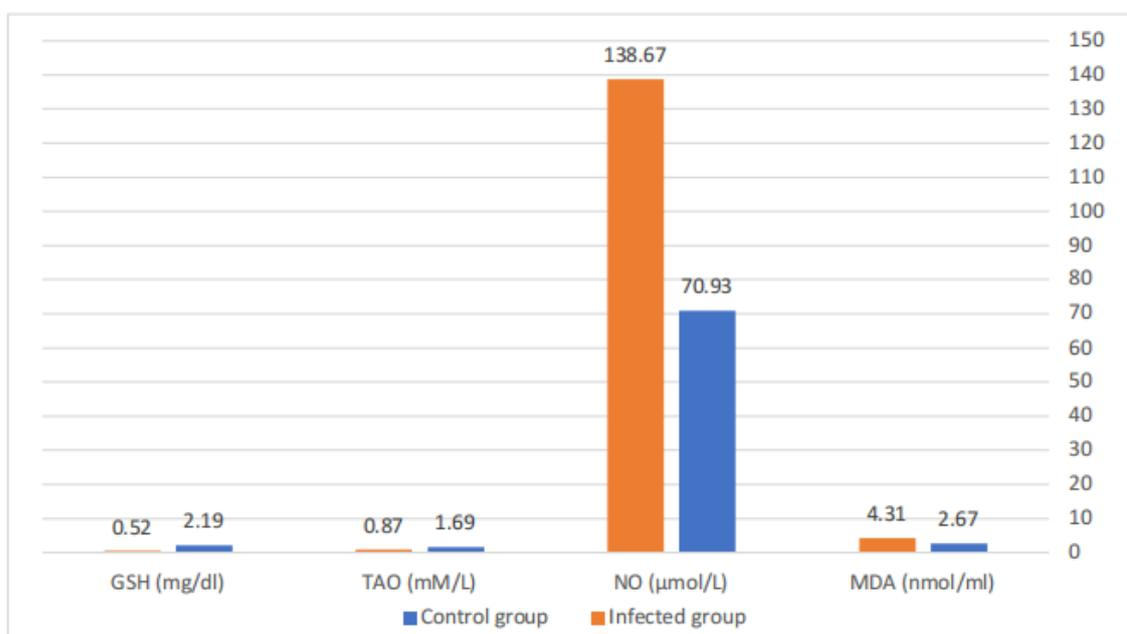

Figure (3). Oxidative stress profiles (Mean± S.E) for control and infected cattle

Table (2). Milk analysis (Mean± S.E) for control group infected cattle

Milk analysis	Control group	Infected group
Total mesophilic count(CFU/ml)	1.39x10 ⁴ ± 8.62x10 ^{2b}	2.16x10 ⁶ ± 1.59x10 ^{5a}
Fat%	3.67 ± 0.23a	2.28 ± 0.21b
SNF%	8.91 ± 0.53a	8.09 ± 0.59b
Protein%	3.6 ± 0.19a	3.12 ± 0.13b
Salts%	0.79 ± 0.13b	0.87 ± 0.08a
Lactose%	4.39 ± 0.22a	3.49 ± 0.3b
pH value	6.65 ± 0.31a	6.89 ± 0.54a
MSCC/ml	9.31x10 ⁵ ± 5.32x10 ^{4b}	1.21x10 ⁶ ±9.06x10 ^{4a}

*a, b in the same raw indicate significant differences at p<0.05

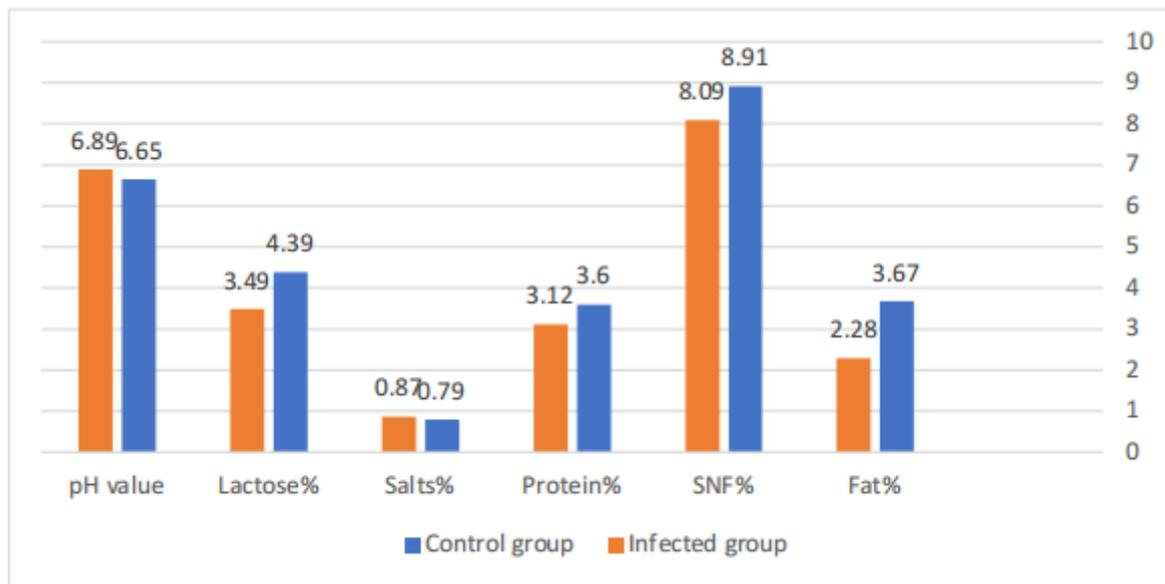

Figure (4). Milk analysis (Mean± S.E) for control group infected cattle

Discussion

Fascioliasis is a pasture-borne parasitic disease commonly diagnosed by fecal examination. While fecal examination is considered accurate and conclusive in positive cases, its sensitivity in the early stages of infection—before flukes begin egg production—or in low-intensity infections remains limited (George *et al.*, 2019; May *et al.*, 2019; Corrales *et al.*, 2021). This limitation aligns well with our data, where eggs of *Fasciola hepatica* were initially absent in the feces of 10 cattle at the study's onset, despite these animals testing positive by ELISA in milk. Subsequent repeated fecal examinations one month later confirmed the presence of *F. hepatica* eggs in these cases, illustrating the temporal diagnostic advantage of ELISA for early detection.

The prevalence of *F. hepatica* infection among the studied cattle was 27%, as determined by both fecal examination and ELISA testing on milk samples. This figure corresponds closely to previous reports by Morsy *et al.* (2005) in Al-Fayoum Governorate (25.5%), Haridy *et al.* (2006) in Gharbia Governorate (21.8%), and Elshraway and Mahmoud (2017) in El-Kharga Governorate (30.88%). However, our prevalence is considerably higher than the extremely low rate reported by Elmonir *et al.* (2015) in Elmahalla Elkobra Abattoir (0.14%), yet substantially lower than the higher preva-

lence reported by Sotohy *et al.* (2019) in New-Valley Governorate (58.3%), Pfukenyi and Mukaratirwa (2004) in Zimbabwe (37.1%), and Abraham and Jude (2014) in Nigeria (44.8%). These discrepancies are likely attributable to differences in climatic conditions affecting the intermediate snail host's distribution and survival of infective stages, variable prophylactic strategies, and animal management practices, including diet.

Milk-based ELISA tests offer distinct advantages, including simplicity in collection, ability to store larger volumes for analysis, and non-invasive sampling, making them increasingly favored for farm-level diagnosis and monitoring of fasciolosis (Bennema *et al.*, 2009; Charlier *et al.*, 2014). Our study's data demonstrated significant elevations in hepatic enzymes (ALT, AST, GDH, GGT), as well as urea and creatinine in infected cattle, which corroborates the association between liver inflammation and raised serum enzyme levels described by Hill *et al.* (2010). The marked increase in serum GGT levels has been linked to bile duct damage caused by *Fasciola* spp., specifically hyperplastic cholangitis and biliary epithelial injury (May *et al.*, 2017; Agneessens *et al.*, 2000; Bellet *et al.*, 2016).

Furthermore, the elevated serum urea and creatinine observed in infected animals suggest renal involvement, potentially explained by

immune complex deposition causing membranoproliferative glomerulonephritis, as reported by **Bennema *et al.* (2010)**. Such renal pathology underscores the systemic impact of fascioliasis beyond hepatic tissue.

Our immunological findings reveal a distinct cytokine profile in infected cattle, characterized by significantly increased IL-4, IL-10, and TGF- β 1, coupled with a slight reduction in IFN- γ compared to controls (Table 1). This pattern likely reflects an anti-inflammatory, Th2-skewed immune response indicative of chronic infection and immune modulation by *F. hepatica*. **Ersbøll *et al.* (2006)** and **Mazeri *et al.* (2016)** demonstrated inhibition or low expression of IFN- γ genes in infected hepatic tissues, consistent with our findings. Elevated IL-4 and IL-10 gene expression have similarly been observed in cattle naturally infected with *F. hepatica* (**Bennema *et al.*, 2010**; **Kuerpick *et al.*, 2013**). The induction of regulatory cytokines such as IL-10 and TGF- β 1 is crucial for limiting immune-mediated pathology while promoting tissue repair and fibrosis, which may encapsulate flukes and prevent hepatic parenchymal invasion, thus enhancing host defense (**May *et al.*, 2017**).

Oxidative stress markers also support this pathophysiological narrative: our study found significantly increased levels of malondialdehyde (MDA), a biomarker of lipid peroxidation, in infected cattle. This aligns with prior reports attributing elevated MDA to free radical-mediated oxidative stress induced by *Fasciola* spp. invasion (**Byrn *et al.*, 2016**; **Morgan *et al.*, 2013**; **Van Dijk *et al.*, 2010**; **Bellet *et al.*, 2016**; **Hill *et al.*, 2010**). Such oxidative stress may exacerbate hepatic damage and systemic inflammation in infected cattle.

Milk composition analysis (Table 2) revealed that *F. hepatica* infection is associated with significant reductions in fat, protein, solids-not-fat (SNF), and lactose content, indicating compromised milk quality. This finding echoes **May *et al.* (2019)**, who reported lower milk fat and protein percentages in infected cows, and the recent observations of **Oehm *et al.* (2023)** in German Holstein herds. **Dowling *et al.* (2025)** further emphasized the economic repercussions linked to reduced milk fat in infected animals. Contrarily, **Michalski (2002)** reported increased milk protein, fat, lactose percentages,

and somatic cell counts in infected cows, highlighting the variability in clinical manifestations that may depend on breed, infection intensity, or management conditions.

The increased total mesophilic counts in milk from infected cows ($1.39 \times 10^4 \pm 8.62 \times 10^2$) compared to controls ($2.16 \times 10^6 \pm 1.59 \times 10^5$) suggest poorer udder health in affected animals, corroborating the findings of **Mena and Marwa (2021)**, who observed elevated bacterial counts in ELISA-positive samples. The slight increase in milk salt percentage in infected cows may be attributable to inflammation-induced alterations in milk secretion.

On the other hand, it is noteworthy that nematode infections have been reported to exert minimal impact on milk yield and composition (**Dank *et al.*, 2015**), emphasizing the specific detrimental influence of fascioliasis.

Taken together, these findings underscore the multifaceted impact of *F. hepatica* infection not only on hepatic and immunological health but also on milk quality and farm economics, warranting continued surveillance and incorporation of sensitive diagnostic tools such as milk ELISA for early detection and management.

Conclusions

Fasciola infection acts as a significant stressor on cattle health by activating the immune system and inducing physiological alterations. Moreover, infection leads to changes in the compositional constituents of milk, resulting in reduced milk quality. The ELISA technique demonstrates high specificity and sensitivity for detecting *Fasciola* spp. antibodies in both serum and milk samples. Notably, milk sampling is less stressful for animals compared to blood collection, making it a practical tool for on-farm surveillance. Early diagnosis and timely treatment guided by milk ELISA can effectively reduce the morbidity and mortality associated with liver fluke infection. This study provides evidence supporting the successful early implementation of milk-based ELISA as a monitoring tool for *Fasciola* infection in Egyptian cattle.

References

Abraham, J.T. and Jude, I.B. (2014). Fascioliasis in cattle and goat slaughtered at Calabar abattoirs. *J. Biol. Agric. Health.* 2014;4

- (18):34–41
- Agnessens, J.; Claerebout, E.; Dorny, P.; Borgsteede, F.H.M. and Vercruysse, J. (2000).** Nematode parasitism in adult dairy cows in Belgium. *Vet. Parasitol.* 2000, 90, 83–92.
- Andreas, W.; Oehm, Yury Zablotski ;Martina Hoedemaker; Amley Campe; Christina Strube; Daniela Jordan; Andrea Springer; Markus Klawitter and Gabriela Knubben-Schweizer (2023).** Associations of production characteristics with the on – farm presence of *Fasciola hepatica* in dairy cows vary across production levels and indicate differences between breeds. *J.Pone.* 2023; 17,18 (11): e0294601.
- Andrews, S.J. (1999).** The Life Cycle of *F. hepatica*. 3rd Edition, CABI Publishing, Wallingford, 1-30.
- Arjona, R.; Riancho, J.A.; Aguado, J.M.; Salesa, R. and González-Macias, J. (1995).** Fascioliasis in developed countries: a review of classic and aberrant forms of the disease. *Medicine (Baltimore)*. 1995 Jan; 74 (1):13-23.
- Attia, M.; Saad, M.F. and Abdel Salam, A. (2017).** Milk as a substitute for serum in diagnosis of toxoplasmosis in goats. *J. Egypt Soc Parasitol* 47 (1): 227-234.
- Behm, C. and Sangster, N. (2008).** Pathology, pathophysiology and clinical aspects. In *Agricultural Advisory Service: Aarhus*; 2008. 38.
- Bellet, C.; Green, M.J.; Vickers, M.; Forbes, A.; Berry, E. and Kaler, J. (2016).** Ostertagia spp., rumen fluke and liver fluke single and poly-infections in cattle: An abattoir study of prevalence and production impacts in England and Wales. *Prev. Vet. Med.* 2016, 132, 98-106.
- Bennema, S.; Vercruysse, J.; Claerebout, E.; Schnieder, T.; Strube, C.; Ducheyne, E.; Hendrickx, G. and Charlier, J. (2009).** The use of bulk-tank milk ELISAs to assess the spatial distribution of *Fasciola hepatica* Ostertagia ostertagi and *Dictyocaulus viviparus* in dairy cattle in Flanders (Belgium). *Vet. Parasitol.* 165, 51–57.
- Bennema, S.C.; Ducheyne, E.; Vercruysse, J.; Claerebout, E.; Hendrickx, G. and Charlier, J. (2010).** Relative importance of management, meteorological and environmental factors in the spatial distribution of *Fasciola hepatica* in dairy cattle in a temperate climate zone. *Int. J. Parasitol.*, doi: 10.1016/j.ijpara.2010.09.003.
- Bennema, S.C.; Vercruysse, J.; Morgan, E.; Stafford, K.; Höglund, J.; Demeler, J.; von Samson-Himmelstjerna, G. and Charlier, J. (2010).** Epidemiology and risk factors for exposure to gastrointestinal nematodes in dairy herds in northwestern Europe. *Vet. Parasitol.* 2010.
- Boray, J.C. (1969).** Experimental fascioliasis in Australia. *Adv Parasitol.* 1969;7:95–210.
- Byrne, A.W.; McBride, S.; Lahuerta-Marin, A.; Guelbenzu, M.; McNair, J.; Skuce, R.A. and McDowell, S.W.J. (2016).** Liver fluke (*Fasciola hepatica*) infection in cattle in Northern Ireland: a large-scale epidemiological investigation utilising surveillance data. *Parasit Vectors.* 2016; 9:1–14.
- Charlier, J.; Ghebretinsae, A.; Meyns, T.; Czaplicki, G.; Vercruysse, J. and Claerebout, E. (2016).** Antibodies against *Dictyocaulus viviparus* major sperm protein in bulk tank milk: Association with clinical appearance, herd management and milk production. *Vet. Parasitol.* 2016, 232, 36–42.
- Charlier, J.; van der Voort, M.; Kenyon, F.; Skuce, P. and Vercruysse, J. (2014).** Chasing helminths and their economic impact on farmed ruminants. *Trends Parasitol.* 2014, 30, 361–367.
- Corrales, J.L.; Cwiklinski, K.; Verissimo, C.D.M.; Dorey, A.; Lalor, R.; Jewhurst, H. and Dalton, J.P. (2021).** Diagnosis of sheep fasciolosis caused by *Fasciola hepatica* using cathepsin L enzyme-linked immunosorbent assays (ELISA). *Vet. Parasitol.*, 2021, 298, 109517
- Dank, M.; Holzhauer, M.; Veldhuis, A. and Frankena, K. (2015).** Association between *Dictyocaulus viviparus* status and milk production parameters in Dutch dairy herds. *J. Dairy Sci.* 2015, 98, 7741–7747.
- Dowling, A.; Lawrence, K.E.; Howe, L.; Scott, I. and Pomroy, W. (2025).** The milk production impacts of liver fluke (*Fasciola hepatica*) infection in dairy cows on the West Coast of the South Island, New Zealand. *Veterinary Parasitology Vol.* (60):101239.
- Elmonir, W.; Mousa, W. and Sultan, K. (2015).** The Prevalence of Some Parasitic

- Zoonoses in Different Slaughtered Animal Species at Abattoir in the Mid-Delta of Egypt; with Special Reference to its Economic Implications. *Alexandria Journal for Veterinary Sciences*, 47(1): 97-103
- Elshraway, N.T. and Mahmoud, W.G. (2017).** Prevalence of fascioliasis (liver flukes) infection in cattle and buffaloes slaughtered at the municipal abattoir of El-Kharga, Egypt. *Vet World*. 2017 Aug; 10(8): 914-917.
- Ersbøll, A.; Kähler, J.; Pedersen, N.; Thamsborg, S. and Larsen, M. (2006).** Modelling spatial risk factors for occurrence of *Fasciola hepatica* in Danish cattle. In: Proceedings of the 11th International Symposium on Veterinary Epidemiology and Economics; 2006.
- Fanke, J.; Charlier, J.; Steppin, T.; von Samson-Himmelstjerna, G.; Vercruysse, J. and Demeler, J. (2017).** Economic assessment of *Ostertagia ostertagi* and *Fasciola hepatica* infections in dairy cattle herds in Germany using Paracalc®. *Vet. Parasitol.* 2017, 240, 39–48.
- Ferronato, J.A.; Ferronato, T.C.; Schneider, M.; Pessoa, L.F.; Blagitz, M.G.; Heinemann, M.B.; Della-Liberia, A.M. and Souza, F.N. (2018).** Diagnosing mastitis in early lactation : Use of somatic cell. California mastitis cell and somatic cell count. *Ital j Anim. Sci.* 17(3): 723-729.
- Field, A. (2013).** Discovering statistics using IBM SPSS statistics .4th edition
- George, S.D.; George, A.J.; Rolfe, P.F. and Emery, D.L. (2019).** Comparative assessment of faecal diagnostics for detection and predictive modelling of endemic *Fasciola hepatica* infection in sheep and cattle on Australian farms. *Vet. Parasitol.*, 2019, 1(133 Suppl):100001
- Gerber (1998).** Lactostar. Firmware rev.1.21# 3560-012203.
- GOVS (1998).** The annual technical veterinary report 1998. General Organization of Veterinary Services, Cairo, Egypt.
- Haridy, F.M.; El-Sherbiny, G.T. and Morsy, T.A. (2006).** Some parasitic flukes infecting farm animals in Al-Santa center, Gharbia governorate, Egypt. *J. Egypt. Soc. Parasitol.* 2006;36:259–264
- Harlow, E. and Lane, D. (1988).** Antibodies. Cold Spring Harbor Laboratory, 1988.
- Hawramy, T.A.; Saeed, K.A.; Qaradaghy, S.H.; Karboli, T.A.; Nore, B.F. and Bayati, N.H. (2012).** Sporadic incidence of Fascioliasis detected during hepatobiliary procedures: a study of 18 patients from Sulaimaniyah governorate. *BMC Res Notes*. 2012 Dec 21; 5:691.
- Hill, F.I.; Reichel, M.P. and Tisdall, D.J. (2010).** Use of molecular and milk production information for the cost-effective diagnosis of bovine viral diarrhoea infection in New Zealand dairy cattle. *Vet. Microbiol.* 142.
- ISO International Standard Organization (2013).** ISO standard DIS 4833-1:2013 (E). Microbiology of food and feeding stuff/ Horizontal method for the enumeration of microorganism / colony count technique at 30°C. ISO/TC34/SC9 – microbiology 1:9.
- ISO International Standard Organization (2017).** ISO standard 6887-1:2017. Milk and milk products, general guidelines for preparation of test samples, initial suspension and decimal dilution for microbiological examination. ISO/TC 34/SC 0—Microbiology 2:26.
- Kuerpick, B.; Conraths, F.J.; Staubach, C.; Fröhlich, A.; Schnieder, T. and Strube, C. (2013).** Seroprevalence and GIS-supported risk factor analysis of *Fasciola hepatica* infections in dairy herds in Germany. *Parasitology* 2013, 140, 1051–1060.
- May, K.; Brügemann, K.; König, S. and Strube, C. (2017).** Patent gastrointestinal nematode infections in organically and conventionally pastured dairy cows and their impact on individual milk and fertility parameters. *Vet. Parasitol.* 2017, 245, 119–127.
- May, K.; Brügemann, K.; König, S. and Strube, C. (2019).** Patent infections with *Fasciola hepatica* and paramphistomes (*Calicophoron daubneyi*) in dairy cows and association of fasciolosis with individual milk production and fertility parameters. *Vet. Parasitol.* 2019, 267, 31-43.
- Mazeri, S.; Sargison, N.; Kelly, R.F.; Barend, M. and Handel, I. (2016).** Evaluation of the performance of five diagnostic tests for *Fasciola hepatica* infection in naturally in-

- fectured cattle using a Bayesian no gold standard approach. *PLoS One*. 2016; 11: e0161621.
- Mena, F. Saad and Marwa, M. Attia (2021).** Milk as a new diagnostic tool for rapid detection of Fascioliasis in Dairy Goats using Excretory / Secretory Antigen. *Acta Parasitol*, Jun; 66 (2) :336 -345.
- Michalski, Mirosław (2002).** The influence of *Fasciola Hepatica* invasion on the assorted milk quality parameters in cows. *Wiad Parazytol* , 48 (2): 225-9.
- Morgan, E.R.; Charlier, J.; Hendrickx, G.; Biggeri, A.; Catalan, D.; von Samson-Himmelstjerna, G.; Demeler, J.; Müller, E.; Van Dijk, J. and Kenyon, F. (2013).** Global change and helminth infections in grazing ruminants in Europe: Impacts, trends and sustainable solutions. *Agriculture* 2013, 3, 484–502.
- Morsy, T.A.; Salem, H.S.; Haridy, F.M.; Rifaat, M.M.; Abo-Zenadah, N.Y. and Adel El-Kadi, M. (2005).** Farm animals' fascioliasis in Ezbet El-Bakly (Tamyia center) Al-Fayoum governorate. *J. Egypt. Soc. Parasitol*. 2005;35:825–832.
- Nasreldin, N. and Zaki, R.S. (2020).** Biochemical and immunological investigation of fascioliasis in cattle in Egypt. *Veterinary World*,13(5) :923-930.
- Novobilský, A. and Höglund, J. (2009).** Economic assessment of *Fasciola hepatica* infections in dairy cattle. *Vet Parasitol*, 2009, 114, 215-320.
- Pfukenyi, D.M. and Mukaratirwa, S. (2004).** A retrospective study of the prevalence and seasonal variation of *Fasciola gigantica* in cattle slaughtered in the major Abattoirs of Zimbabwe between 1990 and 1999. *Onderstepoort J. Vet. Res.* 2004;71:181–187.
- Sotohy, S.A.; Hassan, A.; Mahmoud, W. and Khedr, A. (2019).** 'Prevalence and histopathological changes of bovine fascioliasis, with unusual migration to lung in new-valley governorate', *Assiut Veterinary Medical Journal*, 65(161), pp. 43-49. doi: 10.21608/avmj.2019.168743.
- Soulsby, E. (1968).** Helminths, arthropods and protozoa of domesticated animals. Balliere Tindall. 7th edition ed. London: Balliere, Tindall and cassell.
- Van Dijk, J.; Sargison, N.D.; Kenyon, F. and Skuce, P.J. (2010).** Climate change and infectious disease: Helminthological challenges to farmed ruminants in temperate regions. *Animal* 2010, 4, 377–392.
- Vercruysse, J. and Claerebout E. (2001).** Treatment vs non-treatment of helminth infections in cattle: defining the threshold. *Vet Parasitol*. 2001; 98:195–214.
- Vignoles, P.; Dreyfuss, G. and Rondelaud, D. (2015).** *Fasciola hepatica*: comparative metacercarial productions in experimentally-infected *Galba truncatula* and *Pseudosuccinea columella*. *Parasite*. 2015; 22: 15.